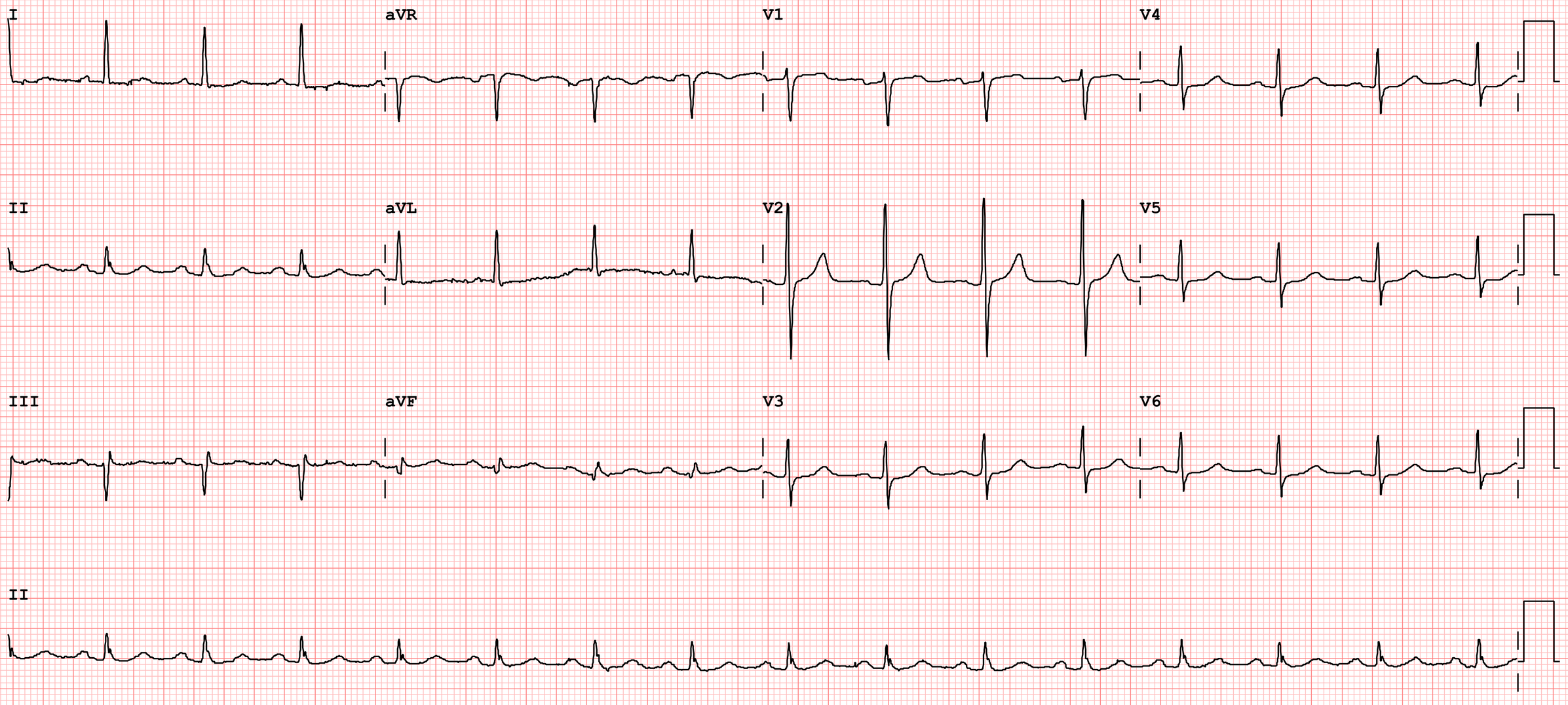
DR P BHUPESHCHENDER 04/08/2021 18:55:08

74 Years Male SRINIVASA HEART CENTRE,HNK,WGL.

Rate	92	. SINUS RHYTHM	normal P axis, V-rate 50- 99
RR	652	. ABNORMAL R-WAVE PROGRESSION, EARLY TRANSITION	QRS area>0 in V2
PR	170		
QRSD	90		
QT	360		
QTcB	446		
QTcF	415		
--AXIS--			
P	46		
QRS	5		
T	64		

- OTHERWISE NORMAL ECG -

12 Lead; Standard Placement Unconfirmed Diagnosis



Device: Speed: 25 mm/sec Limb: 10 mm/mV Chest: 10.0 mm/mV F 60~ 0.15-150 Hz 100B CL P?